Electronic Supplementary Material (ESI) for Food & Function. This journal is © The Royal Society of Chemistry 2020



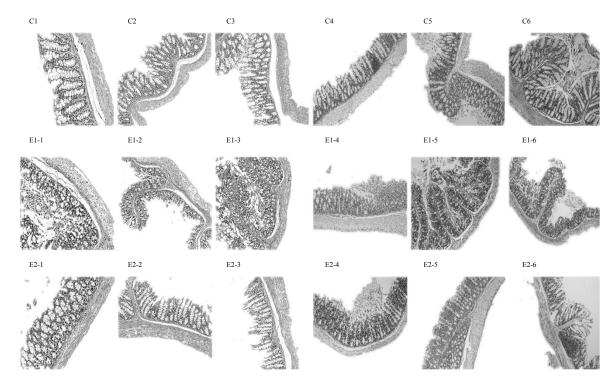

Supplementary Figure 1 Changes of histological morphology of the colonic mucosa at the end of experiment (n = 6 in each group).